Supplemental Fig. 2



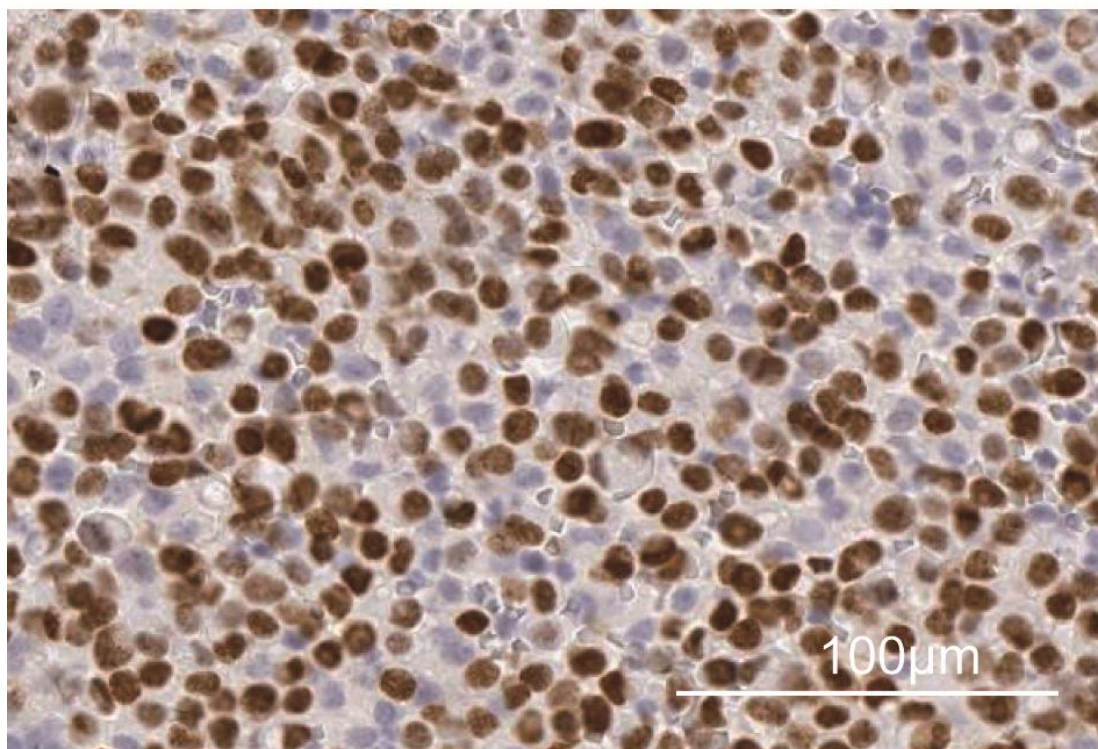

Immunohistochemical staining for GATA3 using a cell block specimen of ascites. Tumor cells in the ascitic fluid were strongly positive for GATA3. Scale bar = 100 µm.